

Image in cardiology

Three-dimensional Transesophageal Echocardiography Before Transcatheter Aortic Valve Implantation



Ecocardiografía transesofágica 3D preimplante percutáneo de válvula aórtica

Ana Isabel Azevedo,* Ricardo Fontes-Carvalho, and Francisco Sampaio

Department of Cardiology, Vila Nova de Gaia/Espinho Hospital Centre, Vila Nova de Gaia, Portugal

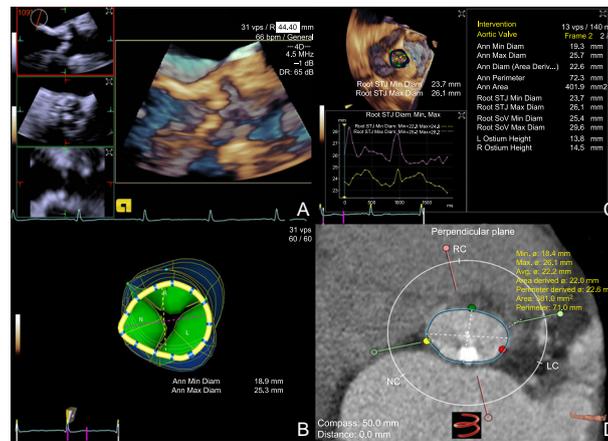

Figure.

Multimodality imaging plays an important role in preprocedural planning of transcatheter aortic valve implantation. A combination of multidetector computed tomography and transesophageal echocardiography (TEE) assessment is frequently used.

We used a recently commercially available 3-dimensional (3D) TEE probe (Z6Ms, Siemens Medical Solutions, Inc., Mountain View, California, USA) for aortic valve evaluation of a 95 year-old woman, referred to transcatheter aortic valve implantation for severe aortic stenosis (Figure A, Video 1 of the supplementary material). The eSie Valves software (Siemens Medical Solutions, Inc., Mountain View, California, USA) was used for the analysis (Figure B). Aortic annulus dimensions derived from TEE and multidetector computed tomography—using 3mensio software (3mensio Medical Imaging BV, Bilthoven, The Netherlands)—were compared.

Semiautomated TEE analysis showed a maximum and minimum annular diameter of 26 mm and 19 mm and a 72-mm perimeter (Figure C). By multidetector computed tomography evaluation, the maximum annular diameter was 26 mm, the minimum was 18 mm and the perimeter was 71 mm (Figure D).

The 3D TEE transducer and eSie Valves software have recently been approved by the Food and Drug Administration. The probe allows $90^\circ \times 90^\circ$ real-time acquisition and full-volume color Doppler. The eSie Valves software provides rapid semiautomated valve measurements. This case suggests that the combination of a new 3D TEE probe and eSie Valves software may allow accurate measurements of the aortic valve annulus. To our knowledge, this is the first direct comparison between the 2 methods in preprocedural planning of transcatheter aortic valve implantation.

SUPPLEMENTARY MATERIAL



Supplementary material associated with this article can be found in the online version available at [doi:10.1016/j.rec.2015.11.024](https://doi.org/10.1016/j.rec.2015.11.024).

* Corresponding author:

E-mail address: ana.isabel.az@gmail.com (A.I. Azevedo).

Available online 11 May 2016