

Image in cardiology

Degenerative Pattern of a Percutaneous Aortic Valve

Patrón de degeneración de una válvula aórtica percutánea

Isaac Pascual, Pablo Avanzas, and César Morís*

Área del Corazón, Hospital Universitario Central de Asturias, Oviedo, Asturias, Spain

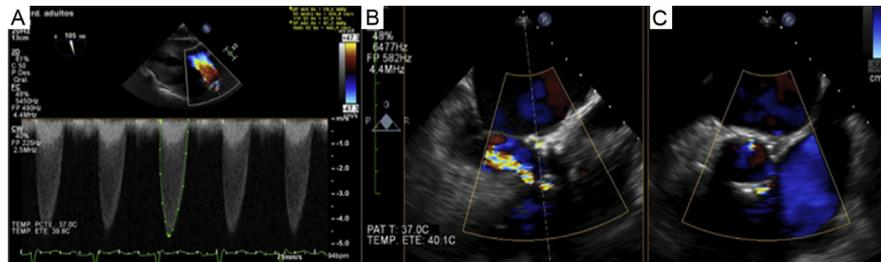

Figure 1.

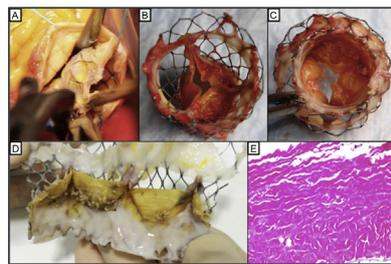

Figure 2.

A 58-year-old man with cirrhosis (Child A6) had severe symptomatic stenosis of a bicuspid aortic valve. The multidisciplinary Heart Team decided on treatment by percutaneous aortic valve implantation (29-mm CoreValve, femoral approach), which was successfully carried out, with no complications. Following the procedure, the patient was asymptomatic and transprosthetic pressure gradients were stable. The cirrhosis was stabilized by abstinence from alcohol consumption, optimized medical treatment, and elimination of esophageal varices by band ligation. Five years later, the patient was hospitalized for dyspnea. Transthoracic echocardiography showed elevated maximum and mean transvalvular gradients (87.7/50.6 mmHg), with severe aortic regurgitation (Figure 1A). Transesophageal echocardiography (TEE) confirmed degeneration of the prosthesis, with severe stenosis due to commissural fusion of 2 leaflets, and significant mixed intraprosthetic and periprosthetic regurgitation (Figure 1B and Figure 1C). There were no lesions on coronary angiography. Computed tomography confirmed commissural fusion with no thickening of the leaflets. Based on the patient's stabilized hepatic condition (Child A2) and periprosthetic regurgitation, we selected surgical treatment. Following debridement and detachment, the prosthetic valve was removed (Figure 2A) and a biological valve was implanted, with no complications.

The explanted valve showed neendothelialization, with complete commissural fusion of 2 leaflets and incipient fusion of the other 2 commissures, as well as calcified nodules, predominantly on the ventricular side of the valve (Figure 2B, Figure 2C, Figure 2D). On microscopic evaluation, the valvular leaflets showed destruction of the collagen fibrillar bundles, with myxoid degenerative changes and dystrophic calcifications, and no inflammation (Figure 2E).

This is the first case in our setting of late degeneration of a self-expanding aortic valve that was surgically removed.

CONFLICTS OF INTEREST

C. Morís is a CoreValve proctor.

* Corresponding author:

E-mail address: cesarmoris@gmail.com (C. Morís).

Available online 10 February 2017

<http://dx.doi.org/10.1016/j.rec.2017.01.016>

1885-5857/© 2016 Sociedad Española de Cardiología. Published by Elsevier España, S.L.U. All rights reserved.